

Parker, Jack, Coey, James, Alambrouk, Tarek, Lakey, Samuel, Green, Thomas, Brown, Alexander, Maxwell, Ian and Ripley, David (2024) Evaluating a Novel AI Tool for Automated Measurement of the Aortic Root and Valve in Cardiac Magnetic Resonance Imaging. Cureus, 16 (5). e59647. ISSN 2168-8184

Downloaded from: http://sure.sunderland.ac.uk/id/eprint/18177/

Usage gu	idelines					
Please	refer	to	the	usage	guidelines	at
http://sure.sunderland.ac.uk/policies.html			or	alternatively	contact	
sure@sun	derland.ac.u	k.				

Evaluating a Novel AI Tool for Automated Measurement of the Aortic Root and Valve in Cardiac Magnetic Resonance Imaging

Jack Parker ¹, ², ³, James Coey ⁴, ¹, ⁵, Tarek Alambrouk ⁶, Samuel M. Lakey ⁷, Thomas Green ⁷, Alexander Brown ⁷, Ian Maxwell ⁸, David P. Ripley ⁷, ⁸

 Health and Life Sciences, Northumbria University, Newcastle upon Tyne, GBR 2. Executive, AIATELLA Oy, Helsinki, FIN 3. Executive, AIATELLA Ltd, Newcastle upon Tyne, GBR 4. School of Medicine, St. George's University International School of Medicine, Newcastle upon Tyne, GBR 5. Imaging, AIATELLA Oy, Helsinki, FIN 6. School of Medicine, St. George's University International School of Medicine, Grenada, GRD 7. Cardiology, Northumbria Healthcare NHS Foundation Trust, Newcastle upon Tyne, GBR 8. Faculty of Health Sciences and Wellbeing, The University of Sunderland, Sunderland, GBR

Corresponding author: Jack Parker, jwsparker5@outlook.com

Abstract

Objective

Evaluating an Artificial Intelligence (AI) tool (AIATELLA) in interpreting Cardiac Magnetic Resonance imaging (CMR) to produce measurements of the aortic root and valve by comparison of accuracy and efficiency with that of three National Health Service (NHS) cardiologists.

Methods

AI-derived aortic root and valve measurements were recorded alongside manual measurements from three experienced NHS Consultant cardiologists over three separate sites in the North East of the United Kingdom. The study utilised a comprehensive dataset of CMR images, with Intraclass Correlation Coefficient (ICC) being the primary measure of concordance between the AI and the cardiologist assessments. Patient imaging was anonymised and blinded at the point of transfer to a secure data server.

Results

The study demonstrates a high level of concordance between AI assessment of the aortic root and valve with NHS cardiologists (ICC of 0.98). Notably, the AI delivered results in 2.6 seconds (+/- 0.532) compared to a mean of 334.5 seconds (+/- 61.9) by the cardiologists, a statistically significant improvement in efficiency without compromising accuracy.

Conclusion

AI's accuracy and speed of analysis suggests it could be a valuable tool in cardiac diagnostics, addressing the challenges of time-consuming and variable clinician-based assessments. This research reinforces AI's role in optimising the patient journey and improving the efficiency of the diagnostic pathway.

Categories: Cardiology, Radiology, Healthcare Technology

Keywords: cardiovascular radiology, artificial intelligence in radiology, aortic root dilation, aortic valve disease, cardiac magnetic resonance (cmr), aortic root, aortic valve, artificial intelligence, interobserver variability, measurement accuracy

Introduction

Aortic pathologies such as valve stenosis and root dilation frequently progress without symptoms, posing significant risks of severe secondary complications if left undiagnosed and untreated. These complications include aneurysmal formation, aortic dissection and/or rupture [1,2,3]. In addition, these conditions are intricately associated with an increased incidence of cardiovascular comorbidities such as chronic kidney disease and atrial fibrillation (27.3% and 15.9% of cases, respectively) [4,5]. Epidemiological data suggest a gradational increase of aortic pathologies with advancing age. The incidence of acute aortic dissection (AAD) in the UK is projected to increase from 3,892 in 2010 to 6,893 in 2050 and due to the high rate of mortality associated with aortic pathology, early detection is paramount, as is regular surveillance of patients diagnosed with aortic root dilation that do not meet surgical criteria [5,6,7]. Cardiac Magnetic Resonance imaging (CMR) has emerged as an essential tool for the non-invasive evaluation and longitudinal monitoring of these conditions. Despite its efficacy, the manual interpretation of CMR data has significant associated time expenditure and susceptibility to interobserver variability [8], underscoring the necessity for

more streamlined and reproducible diagnostic methodologies.

In recent years, Artificial Intelligence (AI) has emerged as a transformative technology in various fields, including healthcare and medical imaging [9]. AI, particularly machine learning and deep learning algorithms, have shown promising results in automating and enhancing the analysis of medical images [10]. These technologies can learn from large volumes of data, identify complex patterns, and make predictions with high accuracy [11]. In the context of medical imaging, AI tools have demonstrated robust results in automating the detection of pathologies such as lung nodules from chest imaging [12]. Other tools are now showing potential in providing a more comprehensive analysis of medical imaging, including diagnostic measurements [13]. Thereby reducing the time and effort by healthcare professionals spent on manual, rule-based tasks and minimizing interobserver variability [14].

The present study introduces a novel AI tool, 'AIATELLA' (version 1.0; AIATELLA Oy, Helsinki, Finland) This tool leverages deep learning algorithms to automate the measurement of the aortic root and valve, which are critical for diagnosing and monitoring aortic pathologies. AIATELLA has been trained on CMR data to accurately identify and measure the aortic root and valve. By comparing AIATELLA's performance with conventional manual measurement techniques, this study aims to evaluate the potential of AI in enhancing the diagnosis and monitoring of aortic pathologies. This could represent a significant step forward in the field of medical imaging, potentially leading to earlier detection and treatment of these conditions.

Materials And Methods

Data Collection

We identified a registry of patients who had undergone CMR imaging for the diagnosis or evaluation of aortic or cardiac disease with SSFP cine sequences using two established MRI systems: Optima MR450w 1.5T (GE, Chicago, USA) and MAGNETOM Aera 1.5T (Siemens Healthineers, Erlangen, Germany). 35 patients were selected from this registry adhering to the criteria in Table 1. Imaging series specific to the aortic root and valve were isolated. The resulting data was anonymised at source prior to transfer to the AI developer. This study received ethical approval from the Northumbria University Ethics Committee under project number 6822. All procedures performed in the study were in accordance with the ethical standards of the institutional and/or national research committee and with the 1964 Helsinki declaration and its later amendments or comparable ethical standards.

Inclusion Criteria	Exclusion Criteria
≥ 18 years old	<18y
Consent obtained for use of de-identified imaging	Bicuspid valve
≥ 1.5T MRI	Known congential pathology
	Previous aortic surgery

TABLE 1: Inclusion and Exclusion Criteria for Imaging Data

Clinical Image Analysis

The cine-CMR images of the aortic root and valve were analysed by three Level 3 SCMR/EuroCMR accredited NHS Consultant cardiologists (CCs) during routine workflow using cvi42[®] software (Calgary, Canada) to produce the ground truth. A timer was used to record time to measure.

Quantitative evaluation of the aortic root and valve was carried out using static images from aortic valve cine sequences that best represented peak systolic and end diastolic phases of the cardiac cycle, in accordance with ESC/EACTS guidelines for the management of valvular heart disease [15]. For the purpose of this study, a singular measurement of the aortic root area was recorded at the level of the Sinuses of Valsalva (SoV). Aortic valve area (AVA) is utilised as a reliable indicator of aortic valve stenosis using CMR, with <1cm² indicative of severe stenosis [16]. In this study, an AVA measurement was obtained during peak systole, at the aortic annulus. An additional method for assessing the aortic root size, as recommended in [17], is to take three linear measurements between valve cusps and three additional linear measurements from each cusp to the adjacent valve commissure, at the level of the SoV. These measurements were obtained during the cardiac cycle's systolic and diastolic phases. The acquisition of all morphometric data by the cardiologists was through the use of cvi42® software (Circle Cardiovascular Imaging Inc., Calgary, Canada), with the duration of measurement time self-documented by the examining observers.

Artificial Intelligence Image Analysis

The anonymised imaging transferred to the AI developer was immediately and randomly assorted to training and validation subsets in a 4:1 ratio. Data storage and analysis by 'AIATELLA' is hosted on the Microsoft Azure Cloud. Training of the AI model first requires the annotation of crucial anatomical landmarks as well as the valve lumen and root area. The training phase in this study utilised model parameters such as weight adjustments and feature extraction in an iterative process. The remaining 20% of the dataset, unseen by the model during its training phase, constituted the validation dataset. This subset functioned as an independent benchmark to assess the trained model accuracy in measuring new data compared to the assessment of three cardiologists. The time taken to analyse these datasets by the 'AIATELLA' algorithm was also recorded independently. Figure 1 provides an illustration of the aortic root and the levels at which measurements were obtained.

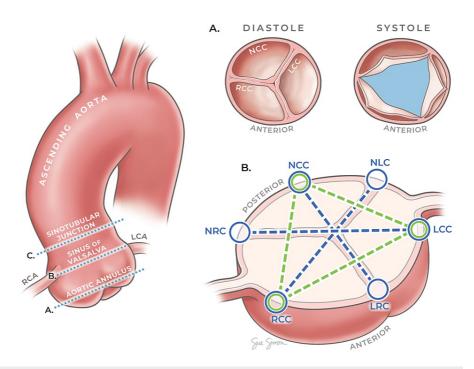

FIGURE 1: Anatomical Cross-Sections and Measurements of the Aortic Root and Valve

This figure provides a comprehensive view of the aortic root, highlighting the levels of the aortic annulus, sinuses of Valsalva (SoV), and sinotubular junction (STJ). The main figure (left) illustrates the overall structure and the specific levels where measurements were taken. The sub-figures (right) provide detailed cross-sectional views at the aortic annulus and SoV levels, indicating the exact points of measurement (Left Coronary Cusp (LCC), Non-Coronary Cusp (NCC), Right Coronary Cusp (RCC), Left-Right Coronary Commissure (LRC), Non-Coronary-Right Commissure (NRC), and Non-Coronary-Left Commissure (NLC)).

Printed with permission from Sue Simon, MS, CMI © CC-BY-ND 2024

Statistical Analysis

The study employed IBM SPSS for statistical analysis, utilising descriptive statistics and ANOVA to compare the measurements across groups. This analysis aimed to rigorously evaluate the performance differences between the cardiologists' assessments and the AI's outputs.

Results

The efficacy of an Artificial Intelligence (AI) tool 'AIATELLA' was evaluated by comparing it with the expertise of three Consultant cardiologists in measuring aortic root and valve structures. An example of the AI analysis is presented in Figure 2.



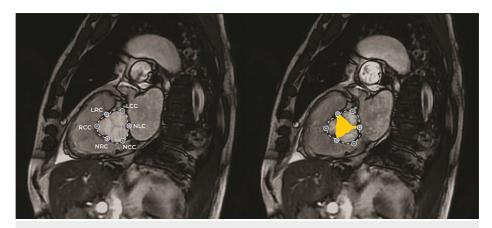

FIGURE 2: CMR Imaging with AI-Generated Measurements and Landmarks

This figure presents an example of the Cardiovascular Magnetic Resonance (CMR) imaging used in this study, featuring Al-generated measurements. The left panel illustrates the diastolic phase of the cardiac cycle, showcasing Al-identified anatomical landmarks including the Left Coronary Cusp (LCC), Non-Coronary Cusp (NCC), Right Coronary Cusp (RCC), Left-Right Coronary Commissure (LRC), Non-Coronary-Right Commissure (NRC), and Non-Coronary-Left Commissure (NLC). The right panel depicts the systolic phase of the cardiac cycle, highlighting both the Al-detected landmarks and the area measurement of the aortic valve lumen, represented in yellow.

Depicted in Table 2, statistical analysis demonstrated substantial agreement between the AI-generated measurements and those conducted by the cardiologists, supporting the AI's capacity for accurate Cardiac Magnetic Resonance (CMR) analysis. Interclass Correlation Coefficient (ICC) values indicate statistically significant congruity across all observers. When considering interobserver variability, the measurements of the human observers showed a higher variance compared to AIATELLA (Humans: ICC Systole range 0.912 - 0.987, ICC Diastole range 0.902 - 0.986) whereas the AI tool showed a more precise range (AIATELLA: ICC Systole range 0.9 - 0.979, ICC Diastole range 0.962 - 0.979).

	Image Phase	Image Phase		
Observer	Systole	Diastole		
Human Only	0.972 (0.912 - 0.987)	0.969 (0.902 - 0.986)		
Combined	0.959 (0.9 - 0.979)	0.962 (0.915 - 0.979)		

TABLE 2: Agreement Between Observers

This table shows the intraclass correlation coefficients (ICCs) demonstrating agreement levels between the human observers (CC1, CC2, and CC3) and all observers combined (CC1, CC2, CC3, AIATELLA) for both systole and diastole phases. The ICC values, given with 95% confidence intervals (CI), provide a measure of the reliability of measurements taken by the observers. The ICC values indicate high reliability in measurements across both phases.

CC - Consultant Cardiologist.

The speed of the AI tool was significant; the mean time to complete measurement was 2.6 seconds (+/-0.532) compared to a mean of 334.5 seconds (+/-61.9) by the cardiologists, as shown in Table 3.



Observer	Mean Time (seconds)	Std Dev
CC1	DNR	N/A
CC2	368	83.074
CC3	301	40.704
AIATELLA	2.61	0.532

TABLE 3: Time Taken to Measure

This table outlines the average time and standard deviation required by each observer to complete the measurements. It highlights the efficiency of the AI tool 'AIATELLA' which significantly outperforms human observers in speed, with a much lower standard deviation, suggesting a consistent performance.

DNR - Did not report.

Discussion

This research critically assessed an artificial intelligence tool, 'AIATELLA' for aortic root and valve analysis, focusing on its accuracy, efficiency, and reliability compared to standard practices in cardiovascular care. This study highlights the potential of AI to supplement healthcare professionals in quantitative evaluation of CMR imaging. The results demonstrated substantial agreement between AI-generated measurements and those conducted by cardiologists, with the AI tool showing notable efficiency and consistency. Here is a structured discussion based on these results:

Requirements of Measurement in Cardiovascular Assessment

Accurate measurement in cardiovascular assessment is paramount for effective diagnosis and treatment planning [18]. This typically involves the evaluation of various cardiac structures, including the aortic root and valve, and their functional parameters across different phases of the cardiac cycle. These measurements provide critical insights into the patient's cardiovascular health and guide therapeutic interventions.

Limitations of Manual Methods

However, manual methods of cardiovascular measurement, typically conducted by human observers, have inherent limitations [19,20]. Firstly, these methods are time-consuming and require a high level of expertise. This can lead to bottlenecks in high-volume clinical environments and may delay diagnosis and treatment.

Secondly, manual measurements are subject to interobserver and intra-observer variability. Different observers may produce varying measurements for the same anatomical structure, and even the same observer may not produce identical measurements at different times. This variability can impact the consistency of diagnoses and limit the reliability of longitudinal patient monitoring [21,22].

Lastly, manual methods may not fully capture the complex, three-dimensional nature of cardiac structures in certain disease states such as a highly calcified valve. This can lead to oversimplification of these structures and potential inaccuracies in measurement [23].

The integration of AI tools, such as the 'AIATELLA' tool assessed in this study, can help to overcome these limitations. The findings from this study underscore the potential to enhance the precision and efficiency of CMR analysis. The high degree of consistency, as indicated by near-perfect Interclass Correlation Coefficient (ICC) values, suggests that the AI tool can match, if not exceed, the measurement accuracy typically associated with expert human observers. Such an outcome is significant for clinical settings, where the accuracy of aortic root and valve measurements is crucial for diagnosis, treatment planning, and monitoring of cardiac conditions [24].

Efficiency and Error Reduction

The AI tool completed measurements over 100 times faster than Consultant cardiologists utilising current best practice (AI mean 2.6 seconds +/- 0.532, cardiologist mean 334.5 seconds +/- 61.9). This speed, whilst maintaining accuracy, could positively impact clinical workflows, allowing for real-time analysis and immediate decision-making in patient care. Reducing interobserver variability is particularly relevant in ensuring diagnosis consistency, a common challenge in medical imaging where subjective interpretations can lead to outcome variability [19,21].



The Complementary Role of AI Tools in the Diagnostic Process

While AI tools may be more accurate than humans at producing measurements, the diagnostic process involves not only the accurate measurement of anatomical structures, but also the interpretation of these measurements in the context of the patient's overall health status, medical history, and presenting symptoms [25]. Therefore, AI tools such as the one assessed in this study hold great potential in complementing clinicians in the diagnostic process. By automating measurements, these tools can free up valuable time for clinicians, allowing them to focus on interpreting imaging holistically.

AI tools can enhance this process by providing precise and consistent measurements quickly and efficiently [26]. This allows clinicians to dedicate more time to the overall clinical correlation of the case, integrating the AI-generated measurements with other relevant clinical information to arrive at a comprehensive and accurate diagnosis [27].

In this way, AI tools do not replace clinicians but rather serve as valuable aids in the diagnostic process. They combine the strengths of AI precision and speed with the invaluable clinical judgment and experience of healthcare professionals, leading to a more effective and efficient diagnostic process [26,27].

The integration of AI, such as the 'AIATELLA' tool, could be especially beneficial in high-volume clinical environments, where the demand for imaging studies often exceeds the capacity of specialist staff. In addition, implementation in clinical environments with limited access to cardiovascular radiology expertise, could provide benefits in healthcare accessibility and reduced dependency upon specialised clinicians, which are in short supply globally [28].

Limitations and Future Directions

While the results presented are promising, it is important to acknowledge the study's limitations. A relatively small sample size was utilised, which may limit the generalisability of our findings across broader patient populations and varied pathological conditions. The AIATELLA tool must be validated with larger, more diverse cohorts and additional anatomical sites to ensure applicability in a broader clinical context [19]. Future research should also explore integrating AI tools into clinical workflows, assessing the the impact on patient outcomes and healthcare resource utilisation.

Furthermore, the potential for AI to complement the expertise of clinicians suggests a paradigm shift towards a hybrid model of patient care, where AI tools serve as an extension of the clinical team. This model would leverage the speed and consistency of AI while retaining the invaluable clinical judgment and experience of healthcare professionals in care delivery.

Conclusions

In conclusion, this study indicates that AI tools such as 'AIATELLA', can improve the efficiency and consistency of measurement in medical imaging. By reducing measurement times and maintaining a high level of accuracy, AI could assist in improving the overall efficiency of diagnostic pathways by complementing existing workflows. Incorporating AI tools into clinical practice necessitates a mindful review of its limitations and continuous assessment to fine-tune its application in conjunction with human expertise.

Additional Information

Disclosures

Human subjects: Consent was obtained or waived by all participants in this study. Northumbria University Ethics Committee issued approval 6822. This study received ethical approval from the Northumbria University Ethics Committee under project number 6822. All procedures performed in the study were in accordance with the ethical standards of the institutional and/or national research committee and with the 1964 Helsinki declaration and its later amendments or comparable ethical standards. Informed consent was obtained from all individual participants included in the study. Animal subjects: All authors have confirmed that this study did not involve animal subjects or tissue. Conflicts of interest: In compliance with the ICMJE uniform disclosure form, all authors declare the following: Payment/services info: All authors have declared that no financial support was received from any organization for the submitted work. Financial relationships: All authors have declared that they have no financial relationships at present or within the previous three years with any organizations that might have an interest in the submitted work. Intellectual property info: AIATELLA has filed for a patent related to the method utilised by the AI tool to determine key landmarks and produce measurements from medical imaging. Patent application 20235369 -Finland - MACHINE LEARNING BASED LANDMARK OR SEGMENT DETECTION FROM MEDICAL IMAGE DATA. Other relationships: Jack Parker is the CEO and Co-Founder of AIATELLA. He holds a majority shareholding in the company. James Coey is an unpaid advisor to AIATELLA .

Acknowledgements

Data are stored as de-identified participant data which are available on reasonable request to david.ripley@northumbria-healthcare.nhs.uk The authors would like to acknowledge Sue Simon, MS, CMI, for the production of the figure in this article

References

- 1. Wilton E, Jahangiri M: Post-stenotic aortic dilatation. J Cardiothorac Surg. 2006, 1:7. 10.1186/1749-8090-1-7
- Lancellotti P, Magne J, Dulgheru R, et al.: Outcomes of Patients With Asymptomatic Aortic Stenosis Followed Up in Heart Valve Clinics. JAMA Cardiol. 2018, 3:1060-8. 10.1001/jamacardio.2018.3152
- Kalogerakos PD, Zafar MA, Li Y, Mukherjee SK, Ziganshin BA, Rizzo JA, Elefteriades JA: Root Dilatation Is More Malignant Than Ascending Aortic Dilation. J Am Heart Assoc. 2021, 10:e020645. 10.1161/[AHA.120.020645
- Rudolph T K, Messika-Zeitoun D, Frey N, et al.: Impact of selected comorbidities on the presentation and management of aortic stenosis. OpenHeart. 2020, 7:001271-10. 10.1136/openhrt-2020-001271
- Sorber R, Hicks CW: Diagnosis and Management of Acute Aortic Syndromes: Dissection, Penetrating Aortic Ulcer, and Intramural Hematoma. Curr Cardiol Rep. 2022, 24:209-16. 10.1007/s11886-022-01642-3
- Howard DP, Banerjee A, Fairhead JF, Perkins J, Silver LE, Rothwell PM: Population-based study of incidence and outcome of acute aortic dissection and premorbid risk factor control: 10-year results from the Oxford Vascular Study. Circulation. 2013, 127:2031-7. 10.1161/CIRCULATIONAHA.112.000483
- Howard DP, Sideso E, Handa A, Rothwell PM: Incidence, risk factors, outcome and projected future burden of acute aortic dissection. Ann Cardiothorac Surg. 2014, 3:278-84. 10.3978/j.issn.2225-319X.2014.05.14
- Coulden R, Sonnex E: Inter-observer variation in LV analysis in a dedicated CMR unit: the impact of audit and consensus guideline on reproducibility. J Cardiovasc Magn Reson. 2014, 16:P372. 10.1186/1532-429X-16-S1-P372
- 9. Ranschaert, E.R. (2019: Artificial Intelligence in medical imaging. Springer International Publishing,
- Najjar R: Redefining Radiology: A Review of Artificial Intelligence Integration in Medical Imaging . Diagnostics (Basel). 2023, 13:10.3390/diagnostics13172760
- 11. Rajpurkar P, Lungren MP: The Current and Future State of AI Interpretation of Medical Images . N Engl J Med. 2023, 388:1981-90. 10.1056/NEJMra2301725
- Chassagnon G, De Margerie-Mellon C, Vakalopoulou M, Marini R, Hoang-Thi TN, Revel MP, Soyer P: Artificial intelligence in lung cancer: current applications and perspectives . Jpn J Radiol. 2023, 41:235-44. 10.1007/s11604-022-01359-x
- Gålne A, Enqvist O, Sundlöv A, Valind K, Minarik D, Trägårdh E: AI-based quantification of whole-body tumour burden on somatostatin receptor PET/CT. Eur J Hybrid Imaging. 2023, 7:14. 10.1186/s41824-023-00172-7
- Hagiwara A, Fujita S, Ohno Y, Aoki S: Variability and Standardization of Quantitative Imaging: Monoparametric to Multiparametric Quantification, Radiomics, and Artificial Intelligence. Invest Radiol. 2020, 55:601-16. 10.1097/RLI.00000000000666
- 15. Falk V, Baumgartner H, Bax JJ, et al.: 2017 ESC/EACTS Guidelines for the management of valvular heart disease. Eur J Cardiothorac Surg. 2017, 52:616-64. 10.1093/ejcts/ezx324
- Kupfahl C, Honold M, Meinhardt G, Vogelsberg H, Wagner A, Mahrholdt H, Sechtem U: Evaluation of aortic stenosis by cardiovascular magnetic resonance imaging: comparison with established routine clinical techniques. Heart. 2004, 90:893-901. 10.1136/hrt.2003.022376
- Burman ED, Keegan J, & Kilner PJ: Aortic root measurement by cardiovascular magnetic resonance: specification of planes and lines of measurement and corresponding normal values. Circulation. 2008, 2:104-113. 10.1161/CIRCIMAGING.108.768911
- Galati F, Ourselin S, Zuluaga MA: From Accuracy to Reliability and Robustness in Cardiac Magnetic Resonance Image Segmentation: A Review. Applied Sciences. 2022, 12:3936. 10.3390/app12083936
- Guzzetti E, Capoulade R, Tastet L, et al.: Estimation of Stroke Volume and Aortic Valve Area in Patients with Aortic Stenosis: A Comparison of Echocardiography versus Cardiovascular Magnetic Resonance. J Am Soc Echocardiogr. 2020, 33:953-963.e5. 10.1016/j.echo.2020.03.020
- Cai Y, Cai YQ, Tang LY, et al.: Artificial intelligence in the risk prediction models of cardiovascular disease and development of an independent validation screening tool: a systematic review. BMC Med. 2024, 22:56. 10.1186/s12916-024-03273-7
- Wang S, Patel H, Miller T, et al.: AI Based CMR Assessment of Biventricular Function: Clinical Significance of Intervendor Variability and Measurement Errors. JACC Cardiovasc Imaging. 2022, 15:413-27. 10.1016/j.jcmg.2021.08.011
- 22. Sun X, Yin Y, Yang Q, Huo T: Artificial intelligence in cardiovascular diseases: diagnostic and therapeutic perspectives. Eur J Med Res. 2023, 28:242. 10.1186/s40001-023-01065-y
- Bohbot Y, Renard C, Manrique A, Levy F, Maréchaux S, Gerber BL, Tribouilloy C: Usefulness of Cardiac Magnetic Resonance Imaging in Aortic Stenosis. Circ Cardiovasc Imaging. 2020, 13:e010356. 10.1161/CIRCIMAGING.119.010356
- Kramer CM, Barkhausen J, Bucciarelli-Ducci C, Flamm SD, Kim RJ, Nagel E: Standardized cardiovascular magnetic resonance imaging (CMR) protocols: 2020 update. J Cardiovasc Magn Reson. 2020, 22:17. 10.1186/s12968-020-00607-1
- Wong KL, Fortino G, Abbott D: "Deep learning-based cardiovascular image diagnosis: a promising challenge.". Future Generation Computer Systems. 2020, 110:802-811. 10.1016/j.future.2019.09.047
- van Assen M, Muscogiuri G, Caruso D, Lee SJ, Laghi A, De Cecco CN: Artificial intelligence in cardiac radiology. Radiol Med. 2020, 125:1186-99. 10.1007/s11547-020-01277-w
- 27. Sengupta PP, Shrestha S, Berthon B, et al.: Proposed Requirements for Cardiovascular Imaging-Related Machine Learning Evaluation (PRIME): A Checklist: Reviewed by the American College of Cardiology Healthcare Innovation Council. JACC Cardiovasc Imaging. 2020, 13:2017-35. 10.1016/j.jcmg.2020.07.015



28. "Artificial intelligence boosts efficiency and quality in radiology practice" . (2019). Accessed: 2024: https://www.rsna.org/news/2019/march/artificial-intelligence-boosts-efficiency.